



AUBURN UNIVERSITY
AT MONTGOMERY

STUDENT HEALTH SERVICES

P.O. Box 244023
Montgomery, AL 36124
Phone: 334-244-3281
Fax: 334-244-3396

AUTHORIZATION TO RELEASE MEDICAL INFORMATION

Patient Information

Student Number: _____	
Name: <u>Kayla Free</u>	Date of Birth: <u>10/21/99</u>
Address: <u>163 Lawrence St</u>	Phone Number: <u>334-300-2465</u>
City: <u>Prattville</u> State: <u>AL</u> Zip: <u>36067</u>	Email: <u>Kfree17@aum.edu</u>

Please select one of the following:

- ☐ Release information FROM Auburn University at Montgomery Student Health Services to an AUM department/outside medical facility/person (Circle one)
- ☒ Release information from an AUM department/outside medical facility/person (Circle one) TO Auburn University at Montgomery Student Health Services

Outside Medical Facility/ AUM Department/Person

Name: <u>Prattville Baptist ER</u>	Date of Birth: ____/____/____
Address: _____	Phone: _____ Fax: _____
City: _____ State: _____ Zip: _____	Email: _____

Please select one of the following:

- ☒ Fax Records ☐ Mail Records ☐ Hold Records for Patient Pickup

Type(s) of Records Requested:

- ☐ Immunizations ONLY: please specify (if all, put ALL) _____
- ☒ Radiology Report
- ☒ Lab Results
- ☒ General summary of treatment issues, progress, current functioning
- ☒ Other: please specify ER visit notes from March 7, 2024 - March 8, 2024

This consent may be needed at any time by the patient/client, but ending the consent will not cancel any actions that have already taken as allowed by this form. Unless the client wishes to cancel this consent at an earlier time, it will automatically stop upon the date and/or condition indicated below.

Date: _____ Event/Consent: _____

It is understood that the duration of this consent will not be longer than necessary and reasonable to carry out the purpose for which it is given.

Kayla Free
Patient Name or Authorized Representative (Please Print)

Kayla Free
Patient's Signature or Authorized Representative

3/11/24
Date

010308
Last 4 of Patient's Social Security #

[Signature]
Witness Signature (REQUIRED)

3/11/2024
Date

**FAX COVER SHEET**

TO: Warhawk Health Ser. FROM: Lisa McAnnally
COMPANY: AUM COMPANY: Prattville HIM
DATE: 3/11/24 TELEPHONE #: (334) 568-4280
FAX #: 244-3396
TOTAL # OF PAGES: 11
TOTAL NUMBER OF PAGES INCLUDING COVER SHEET: 12
COMMENTS:

This facsimile transmission contains confidential information, some or all of which may be protected health information as defined by the federal Health Insurance Portability & Accountability Act (HIPAA) Privacy Rule. This transmission is intended for the exclusive use of the individual or entity to whom it is addressed and may contain information that is proprietary, privileged, confidential and/or exempt from disclosure under applicable law. If you are not the intended recipient (or an employee or agent responsible for delivering this facsimile transmission to the intended recipient), you are hereby notified that any possession, disclosure, dissemination, distribution or copying of this information is strictly prohibited and may be subject to legal restriction or sanction.

Baptist Health personnel should always include a telephone contact number in the space above.

Emergency Room Report

FREE, KAYLA GRACE - F000259501

* Final Report *

Result type: Emergency Room Report
Result date: March 07, 2024 20:22 CST
Result status: Auth (Verified)
Result title: Headache *ED
Performed by: Pradhan, Mihir M, MD on March 07, 2024 20:26 CST
Verified by: Pradhan, Mihir M, MD on March 08, 2024 18:56 CST
Encounter info: F2406702616, Baptist Prattvi, Prattville Emergency Room, 3/7/2024 - 3/8/2024

* Final Report *

Headache *ED

Patient: **FREE, KAYLA GRACE** MRN: **F000259501** FIN: **F2406702616**
Age: **24 years** Sex: **Female** DOB: **10/21/1999**
Associated Diagnoses: **Tachycardia; Hyperglycemia; Headache**
Author: **Pradhan, Mihir M, MD**

Basic Information

Time seen: Date and time 3/7/2024 20:23:00.

Arrival mode:

Automobile from Home or Work

Additional information: ED Chief Complaint

3/7/2024 19:19 CST ED Chief Complaint HA for past few days, was seen at dr today and possible tension
HA pt reports worsening pain along with elevated HR and BP .

History of Present Illness

The patient presents with headache. The onset was 2 days ago. The course/duration of symptoms is constant. Radiating pain: none. The character of symptoms is tightness. The degree at onset was moderate. The degree at maximum was moderate. The degree at present is none. The exacerbating factor is none. The relieving factor is none. Risk factors consist of none. Prior episodes: none. Ms. Kayla Fry is a pleasant conversation 24-year-old female who sees nurse practitioner at Auburn she has had a headache for 2 days. She usually drinks a lot of coffee". She is try to drink more water or liquid IV and thought that she was dehydrated. Patient has a history of asthma Gastrosoft reflux disease past history significant for ear tubes does not smoke does not drink alcohol uses a Qvar pump for last history. Was a few weeks back. Patient states that she is married does not have any kids. Comes in with complaints of occipital headache. And heart beating fast..

Review of Systems

Constitutional symptoms: Negative except as documented in HPI.

Skin symptoms: Negative except as documented in HPI.

Eye symptoms: Negative except as documented in HPI.

ENMT symptoms: Negative except as documented in HPI.

Respiratory symptoms: Negative except as documented in HPI.

Cardiovascular symptoms: Negative except as documented in HPI.

Printed by: McArnally, Lisa M
Printed on: 3/11/2024 11:42 CDT

3/11/24
Reviewed
Pradhan, Mihir M, MD
Page 1 of 1

Emergency Room Report

FREE, KAYLA GRACE - F000259501

* Final Report *

Gastrointestinal symptoms: Negative except as documented in HPI.
Genitourinary symptoms: Negative except as documented in HPI.
Musculoskeletal symptoms: Negative except as documented in HPI.
Neurologic symptoms: Negative except as documented in HPI.
Psychiatric symptoms: Negative except as documented in HPI.
Endocrine symptoms: Negative except as documented in HPI.
Hematologic/Lymphatic symptoms: Negative except as documented in HPI.
Allergy/Immunologic symptoms: Negative except as documented in HPI.

Health Status

Allergies:

NKA

Allergic Reactions (Selected)

NKA.

Medications:**Home Medications (7) Active**

AirDuo RespiClick 55 mcg-14 mcg/inh Inhalation powder 1 Puff, Inhalation, Twice Daily

Azithromycin 5 Day Dose Pack 250 mg oral tablet 250 mg = 1 Tab, PO, As Directed

Bromfed DM oral syrup 5 mL, PRN, PO, 4 Times A Day

Colace 100 mg oral capsule 100 mg = 1 Cap, PRN, PO, Twice Daily

HOME MEDICATION

hydrocortisone 30 mg rectal suppository 30 mg = 1 Supp, PR, Twice Daily

Nasacort Allergy 24HR 55 mcg/inh nasal spray 2 Spray, NASAL, DAILY

Immunizations:**Last Tetanus: Unknown****No Immunizations UDT Information Found For This Visit****Menstrual history:****LMP: 02/22/2024 00:00****Past Medical/ Family/ Social History****Surgical history:**

Tubes in bilateral ears

Tubes in bilateral ears..

Family history:

Father: HTN - Hypertension; High cholesterol

HTN - Hypertension

Father

High cholesterol

Father

Social history:**Alcohol**

Emergency Room Report

FREE, KAYLA GRACE - F000259501

* Final Report *

Risk Assessment: Denies Alcohol Use; Details: Alcohol Use: No.Details: Alcohol Use: No.**Substance Abuse**Risk Assessment: Denies Substance Abuse; Details: Drug Use: No.Details: Drug Use: No.**Tobacco**Risk Assessment: Denies Tobacco Use; Details: Tobacco Use: Never (less than 100 in lifetime). Non-Smoking Literature: Non-smoker.Details: Tobacco Use: Never (less than 100 in lifetime). Non-Smoking Literature: Non-smoker.Details: Tobacco History: Never smoked. Non-Smoking Literature: Non-smoker.**Physical Examination****Vital Signs****Triage Vital Signs (First Results)**

<u>Label</u>	<u>Result</u>	<u>Date/Time</u>
Respiratory Rate	14 br/min	03/07/2024 19:10
Blood Pressure, Systolic (Monitored)	146 mmHg	03/07/2024 19:10
Blood Pressure, Diastolic (Monitored)	116 mmHg H	03/07/2024 19:10
Blood Pressure, Mean (Monitored)	126 mmHg	03/07/2024 19:10
Temperature, Oral	98.9 DegF	03/07/2024 19:10
SpO2	96 %	03/07/2024 19:10
Heart Rate, Monitored	139 bpm H	03/07/2024 19:10

Measurements

3/7/2024 19:19 CST

CLINICALHEIGHT	66.5 in
CLINICALWEIGHT	65.75 kg
Weight Method	Standing
BMI	23.05
IBW	60 kg

General: Patient 24-year-old female who gives her own history lungs are clear abdomen is soft dry oral mucosa she is tachycardic. Poor skin turgor..**Skin:** Warm.**Head:** Normocephalic.**Neck:** Supple.**Eye:** Pupils are equal, round and reactive to light.**Ears, nose, mouth and throat:** Tympanic membranes clear.**Cardiovascular:** Regular rate and rhythm.**Respiratory:** Lungs are clear to auscultation.**Chest wall:** No tenderness.**Musculoskeletal:** Normal ROM.**Gastrointestinal:** Soft.**Neurological:** Alert and oriented to person, place, time, and situation.**Lymphatics:** No lymphadenopathy.**Psychiatric:** Cooperative.

Emergency Room Report

* Final Report *

FREE, KAYLA GRACE - F000259501

Medical Decision Making

Results review:

ED Lab Results

<u>Assay Result</u>	<u>Date/Time</u>	
Hematology		
WBC	5.5 X10 ³ /uL	03/07/24 19:37
RBC5.07 X 10 ⁶ /uL	03/07/24 19:37	
Hemoglobin	15.2 gm/dl	03/07/24 19:37
Hematocrit	42.4 %	03/07/24 19:37
MCV	84 fL	03/07/24 19:37
MCH	30 pg	03/07/24 19:37
MCHC	36 gm/dl H	03/07/24 19:37
Platelet Count	335 X10 ³ /uL	03/07/24 19:37
RDW	11.9 %	03/07/24 19:37
Automated Differential		
Neutro Auto	87 % H	03/07/24 19:37
Lymph Auto	10 % L	03/07/24 19:37
Mono Auto	3 %	03/07/24 19:37
Eos Auto	0 %	03/07/24 19:37
Basophil Auto	0 %	03/07/24 19:37
Immature Gran Auto	0.2 %	03/07/24 19:37
Neutro Abs	4.8 X10 ³ /uL	03/07/24 19:37
Lymph Abs	0.6 X10 ³ /uL L	03/07/24 19:37
Mono Abs	0.2 X10 ³ /uL	03/07/24 19:37
Eos Abs	0.0 X10 ³ /uL	03/07/24 19:37
Basophil Abs	0.0 X10 ³ /uL	03/07/24 19:37
Immature Gran Abs	0.0 X10 ³ /uL	03/07/24 19:37
NRBC	0.0 /100 WBC	03/07/24 19:37
NRBC Abs	0.0 X10 ³ /uL	03/07/24 19:37
Hematology Other		
BHCG urine, QL	Negative	03/07/24 19:38
Urinalysis		
U Color	Straw	03/07/24 19:40
U Appear	Clear	03/07/24 19:40
U Spec Grav Auto	1.010	03/07/24 19:40
U pH	6.0	03/07/24 19:40
U Protein	NEGATIVE	03/07/24 19:40
U Gluc	3+ (>=1000 mg/dl) A	03/07/24 19:40
U Ketones	NEGATIVE	03/07/24 19:40
U Occult Blood	NEGATIVE	03/07/24 19:40
Ur Leuk est	NEGATIVE	03/07/24 19:40
Ur Nitrite	NEGATIVE	03/07/24 19:40
U Urobilinogen	0.2 E.U./dL	03/07/24 19:40
U Bili	NEGATIVE	03/07/24 19:40
Chemistry		
Chemistry Tests		
Gluc	202 mg/dL H	03/07/24 20:08

Emergency Room Report

FREE, KAYLA GRACE - F000259501

* Final Report *

BUN7 mg/dL	03/07/24 20:08	
Creat	0.88 mg/dL	03/07/24 20:08
eGFR CKD-EPI	94 mL/min/1.73m2	03/07/24 20:08
eCrCl	94 mL/min	03/07/24 20:08
Sodium Ivl	138 mmol/L	03/07/24 20:08
Potassium Ivl	3.6 mmol/L	03/07/24 20:08
Chloride	109 mmol/L H	03/07/24 20:08
CO2	23 mmol/L	03/07/24 20:08
Calcium	8.9 mg/dL	03/07/24 20:08
Total Protein	8.1 gm/dl	03/07/24 20:08
Albumin	4.4 gm/dl	03/07/24 20:08
Alk Phos	54 unit/L	03/07/24 20:08
ALT 25 unit/L	03/07/24 20:08	
AST	20 unit/L	03/07/24 20:08
Bili Total	0.6 mg/dL	03/07/24 20:08
Magnesium Ivl	1.9 mg/dL	03/07/24 20:11
Cardiac Panel		
HS TroponIn	<3.00 ng/L	03/07/24 20:08

Reexamination/ Reevaluation

Vital signs

Vital Signs (Latest Results)

Assay	Result	Date/Time
Temperature, Oral	98.9 DegF	03/07/24 19:10
Heart Rate, Monitored	82 bpm	03/08/24 00:15
Respiratory Rate	18 br/min	03/08/24 00:15
Blood Pressure, Systolic (Monitored)	117 mmHg	03/08/24 00:15
Blood Pressure, Diastolic (Monitored)	85 mmHg	03/08/24 00:15
SpO2	98 %	03/08/24 00:15
Numeric Pain Scale General	5 = Moderate pain	03/07/24 21:02

Impression and Plan

Diagnosis

Diagnosis

Tachycardia (ICD10-CM R00.0, Discharge, Medical)
 Hyperglycemia (ICD10-CM R73.9, Discharge, Medical)
 Headache (ICD10-CM R51.9, Discharge, Medical)

Impression

Calls-Consults

Plan**Condition:** Stable.**Disposition:** Discharged: to home.**Certified medical emergency:** Yes.**Counseled:** Patient, Regarding diagnosis, Regarding diagnostic results, Regarding treatment plan, Patient indicated

Emergency Room Report

* Final Report *

FREE, KAYLA GRACE - F000259501

understanding of instructions.

BH PQRS

High Blood pressure: Reason follow-up not given: known hx of HTN.

Signature Line

(Electronically Signed On 03.08.24 18:56 CST)

Pradhan, Mihir M, MD

Completed Action List:

- * Perform by Pradhan, Mihir M, MD on March 07, 2024 20:26 CST
- * Modify by Pradhan, Mihir M, MD on March 08, 2024 18:56 CST
- * Sign by Pradhan, Mihir M, MD on March 08, 2024 18:56 CST
- * VERIFY by Pradhan, Mihir M, MD on March 08, 2024 18:56 CST

DX Chest Portable
* Final Report *

FREE, KAYLA GRACE - F000259501

Result type: DX Chest Portable
Result date: March 07, 2024 20:04 CST
Result status: Auth (Verified)
Result title: DX Chest Portable
Performed by: Mann, Christy L, ARRT on March 07, 2024 20:17 CST
Verified by: Parkhurst, William M, MD on March 07, 2024 20:17 CST
Encounter info: F2406702616, Baptist Prattvi, Prattville Emergency Room, 3/7/2024 - 3/8/2024

*** Final Report ***

Reason For Exam
Chest Pain

Report
FREE, KAYLA G

EXAM:
DX CHEST PORTABLE

HISTORY:
Chest Pain.

COMPARISON:
No comparisons

FINDINGS:
No focal consolidation, pneumothorax, or pleural effusion. The cardiomediastinal silhouette is unremarkable. The pulmonary vasculature is within normal limits.

IMPRESSION:
No acute cardiopulmonary process.

Workstation: SPACS-READ01-PC
Job ID: 1884358

Signature Line
ELECTRONICALLY SIGNED BY: Parkhurst, William M, MD
PHYSICIAN SIGNED DATE AND TIME 03/07/2024 20:17
TECHNOLOGIST: MPB

Printed by: McAnnally, Lisa M
Printed on: 3/11/2024 11:42 CDT

DX Chest Portable

FREE, KAYLA GRACE - F000259501

*** Final Report ***

DX Chest Portable

This document has an image

Completed Action List:

- * Order by Pradhan, Mihir M, MD on March 07, 2024 19:27 CST
- * Perform by Bailey, Matthew P on March 07, 2024 20:04 CST
- * VERIFY by Parkhurst, William M, MD on March 07, 2024 20:17 CST
- * VERIFY by Parkhurst, William M, MD on March 07, 2024 20:17 CST

CT Brain w/o contrast
* Final Report *

FREE, KAYLA GRACE - F000259501

Result type: CT Brain w/o contrast
Result date: March 07, 2024 20:30 CST
Result status: Auth (Verified)
Result title: CT Brain w/o contrast
Performed by: 24259250 -Cates, Jared on March 07, 2024 20:38 CST
Verified by: Parkhurst, William M, MD on March 07, 2024 20:38 CST
Encounter info: F2406702616, Baptist Prattvi, Prattville Emergency Room, 3/7/2024 - 3/8/2024

*** Final Report ***

Reason For Exam

Headache, acute, normal neuro exam;Other

Report

FREE, KAYLA G

EXAM:

CT BRAIN W/O CONTRAST

HISTORY:

Headache, acute, normal neuro exam. Headache for 3 days. Technique Arctic in ER. Elevated blood pressure.

COMPARISON:

No comparisons

TECHNIQUE:

All CT scans performed at this location utilize dose optimization techniques, including automated exposure control with adjustment of mA and/or kV according to patient size and use of iterative reconstruction technique.

FINDINGS:

No acute intracranial hemorrhage, large vessel infarct, midline shift, mass, hydrocephalus. Gray/white matter differentiation is maintained. Posterior fossa structures are within normal limits. There are no acute fractures. The demonstrated sinuses are clear.

IMPRESSION:

No acute abnormality.

Workstation: SPACS-READ01-PC

Job ID: 1884377

Printed by: McAnnally, Lisa M
Printed on: 3/11/2024 11:42 CDT

Page 1 of 2

CT Brain w/o contrast

FREE, KAYLA GRACE - F000259501

* Final Report *

Signature Line

ELECTRONICALLY SIGNED BY: Parkhurst, William M, MD

PHYSICIAN SIGNED DATE AND TIME 03/07/2024 20:38

TECHNOLOGIST: MPB

CT Brain w/o contrast

This document has an image

Completed Action List:

- * Order by Pradhan, Mihir M, MD on March 07, 2024 20:13 CST
- * Perform by Bailey, Matthew P on March 07, 2024 20:30 CST
- * VERIFY by Parkhurst, William M, MD on March 07, 2024 20:38 CST
- * VERIFY by Parkhurst, William M, MD on March 07, 2024 20:38 CST

FREEL, KAYLA

21-Oct-1999 (24 yr)

Female White

Room: PED30

Loc: 0

Vent. rate
PR interval
QRS duration
QT/QTcB
P-R-T axes

125 BPM
120 ms
72 ms
292/366 ms
76 81 16

07-Mar-2024 19:23:00

ID:000259501

Baptist Health - Prattville-DEFLT ROUTINE RECORD

SINUS TACHYCARDIA WITH SINUS ARRHYTHMIA
NONSPECIFIC ST & T WAVE ABNORMALITY
ABNORMAL ECG

Confirmed by KNAPP, M.D., DAVID (30) on 3/8/2024 9:53:04 PM

Technician:
Test ind:

Comments:

Confirmed By: DAVID KNAPP, M.D.



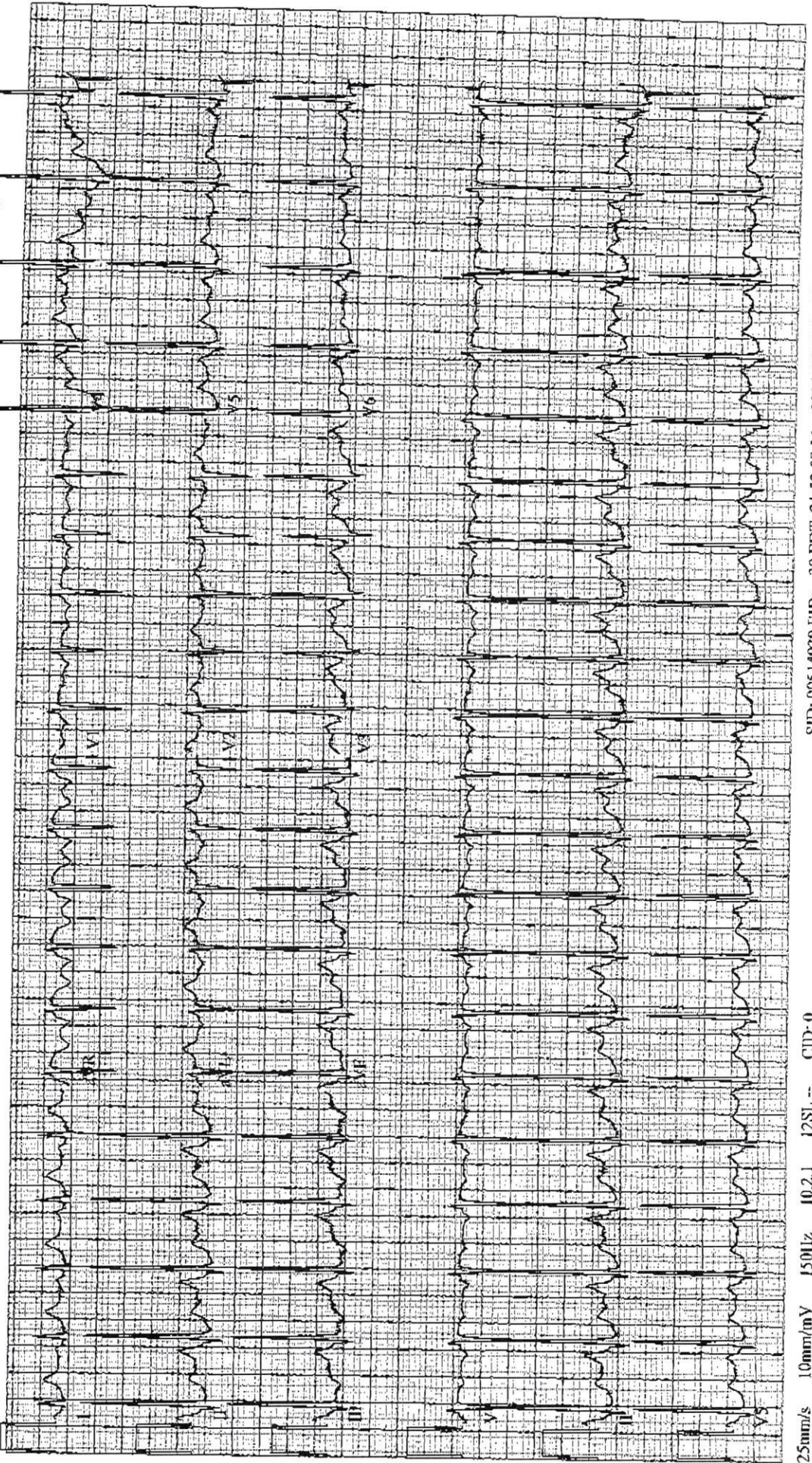

25mm/s 10mm/mV 1501hz 10.2.1 12SL -- CID:0

SID: 00514939 EID: 30 EDT: 21:53 08-Mar-2024 ORDER: 503331949 ACCOUNT: 2406702616