

Steven Yang
DOB: 3/8/59
63yr, male

26-Jul-2022 14:02:45

Vent rate: 69 BPM
PR int: 177 ms
QRS dur: 101 ms
QT/QTc: 381/400 ms
P-R-T axes: 16 38 42

SINUS RHYTHM
NORMAL ECG

UNCONFIRMED REPORT

not HFN

Young, ID:
DOB: 06 DOB: 06
63yr, M 63yr, M

NSP: vasopressin
gabapentin

M. Fairchild
7/26/22 1500



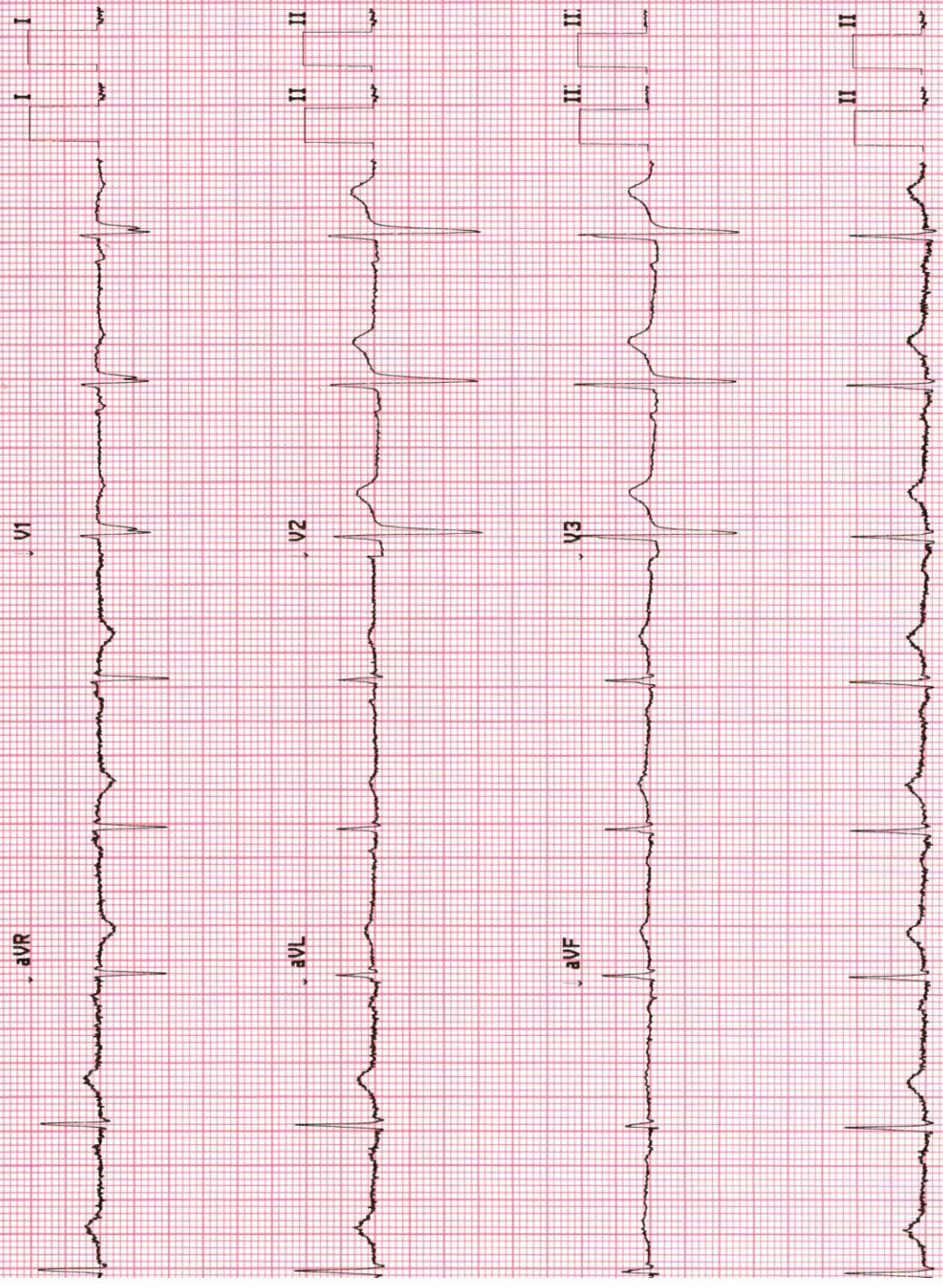

Young, Steven
ID:
DOB: 08-Mar-19
63yr, Male

I

II

III

II