

Diabetes Foot Screen

Name (Last, First, MI)

Cui, Rong

Date:

10 / 28 / 21

Fill in the following blanks with a "Y" or "N" to indicate findings in the right or left foot.

	R	L
Is there a history of a foot ulcer?	<u>N</u>	<u>N</u>
Is there a foot ulcer now?	<u> </u>	<u> </u>
Is there a claw toe deformity?	<u> </u>	<u> </u>
Is there swelling or an abnormal foot shape?	<u> </u>	<u> </u>
Is there elevated skin temperature?	<u> </u>	<u> </u>
Is there limited ankle dorsiflexion?	<u> </u>	<u> </u>
Are the toenails long, thick or ingrown?	<u> </u>	<u> </u>
Is there heavy callous build-up?	<u> </u>	<u> </u>
Is there foot or ankle muscle weakness?	<u> </u>	<u> </u>
Is there an absent pedal pulse?	<u>N</u>	<u>N</u>
Can the patient see the bottom of their feet?	<u>y</u>	<u>y</u>
Are the shoes appropriate in style and fit?	<u>y</u>	<u>y</u>

Note the level of sensation in the circles:

+ = Can feel the 5.07 filament

— = Can't feel the 5.07 filament



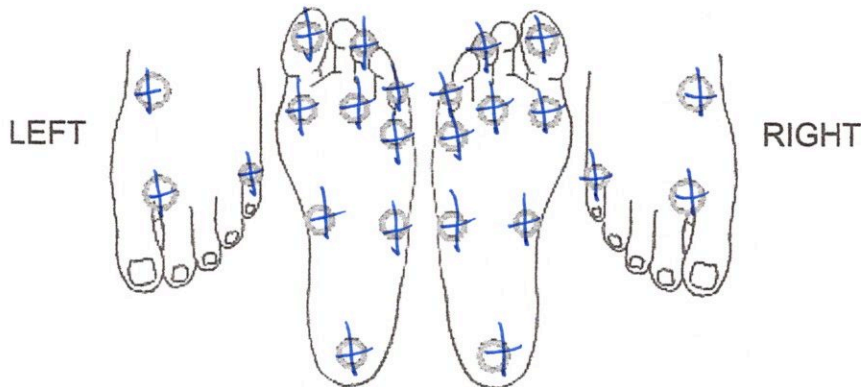

Skin Conditions on the Foot or Between the Toes:

Draw in: Callous  , Pre-ulcer  , Ulcer   (note length and width in cm)
Label with: R - redness, M - maceration, D - dryness, T - Tinea

RISK CATEGORY:

- ☒ 0 No loss of protective sensation.
- ☐ 1 Loss of protective sensation
- ☐ 2 Loss of protective sensation with either high pressure (callous/deformity), or poor circulation.
- ☐ 3 History of plantar ulceration, neuropathic fracture (Charcot foot) or amputation.

Performed by

J. Benton, CLP