

DOB: 25-Apr-1988
35yr, Male

Vent rate: 56 BPM
PR int: 163 ms
QRS dur: 90 ms
QT/QTc: 402/394 ms
P-R-T axes: 48 30 31

POSSIBLE RIGHT VENTRICULAR CONDUCTION DELAY (QR) IN V1/V2
BORDERLINE ECG
UNCONFIRMED REPORT

9/14/2023

Brandon, Gert



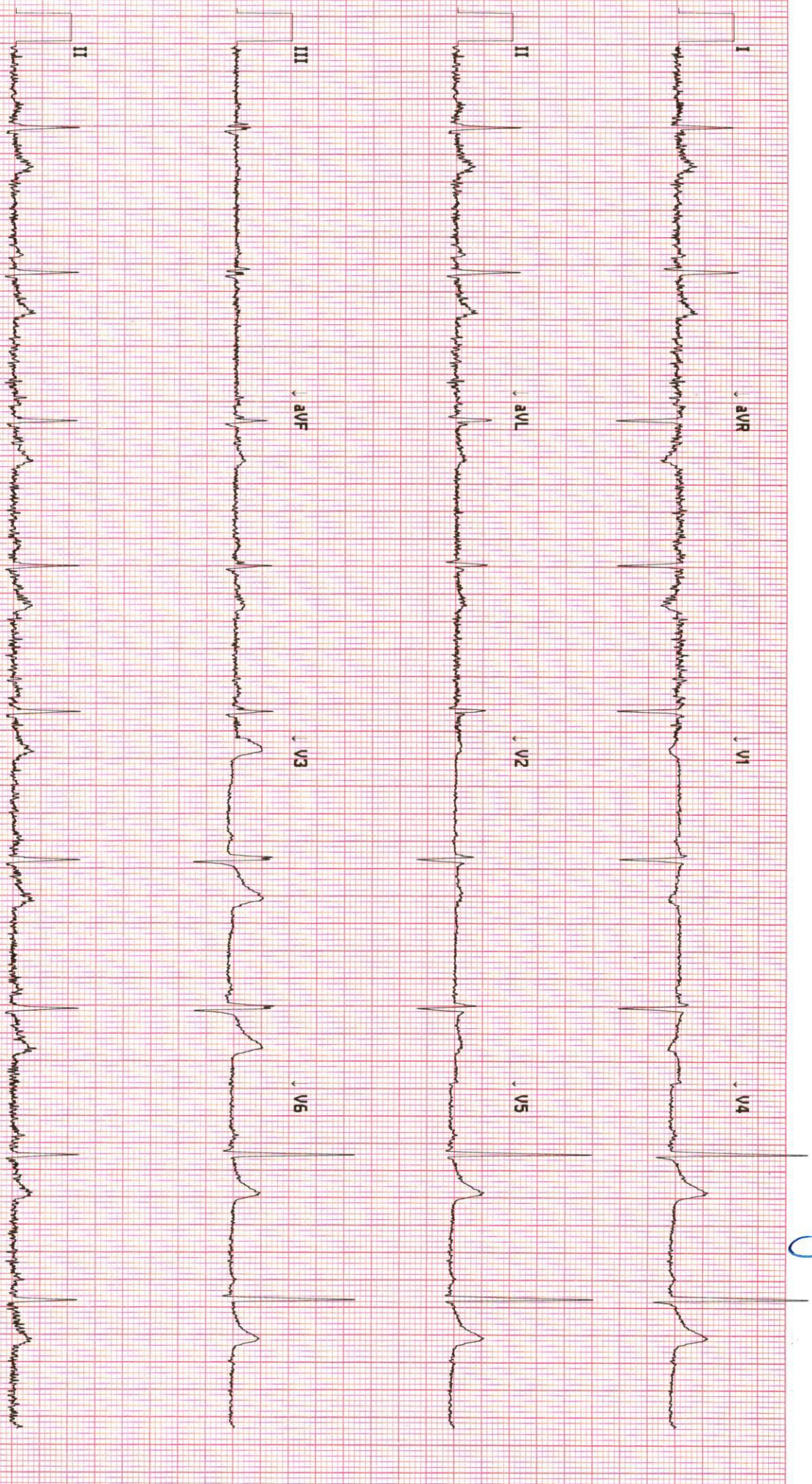

116190431764

No Site Name

HilliroSite[®] 0 Cart # 0 Version 2.1.0.5 Sequence #00592 25mm/s 10mm/mV 0.05-150 Hz